



Interesting MSK Case

Student: Sydney Torres, M3

Faculty: Dr. David A. Bloom & Dr. Aparna Joshi

University of Michigan
Department of Radiology

History

CC: lower back pain

HPI: 12 y.o. female presents to her PCP with persistent, worsening lower back / sacral pain 2 months after a fall. Pain is worse while sitting, at the end of the day, and when more active. She stands while eating dinner and frequently adjusts while sitting at school. No numbness, tingling, or difficulty with voiding or BMs.



History

PMHx: Acne vulgaris, eczema herpeticum, seasonal allergies, ADHD

PSHx: None

Med: Doxycycline, Valtrex, Cetirizine, Astaris

All: Egg, seafood, peanuts

SHx: Active. Great student. Adopted from Serbia at 5 y.o., Bosnian ancestry. Before 5, malnourished, dental issues, and heavy tobacco exposure

Fam Hx: Unknown

Physical Exam

- 85th percentile weight
- 92nd percentile height
- MSK: Firm mass in gluteal cleft, fixed and slightly tender
- Neuro: Unremarkable



→ XR Spine Sacrum Coccyx

Radiography

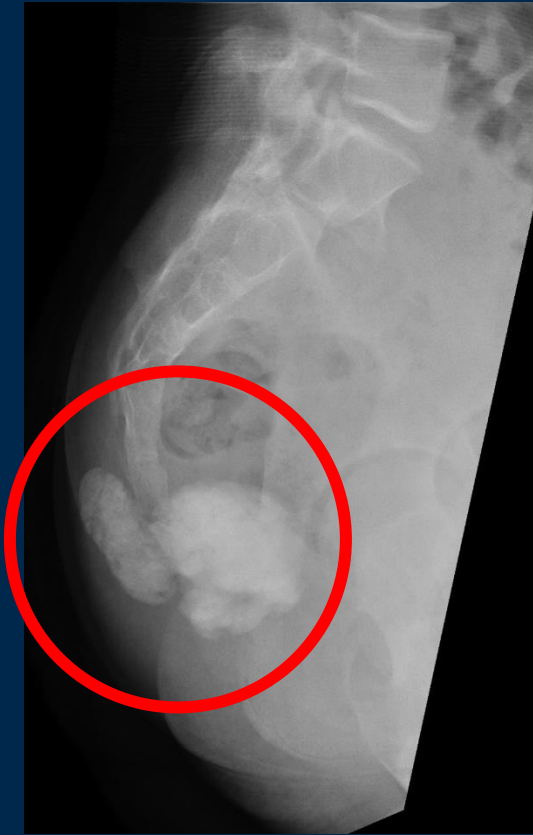

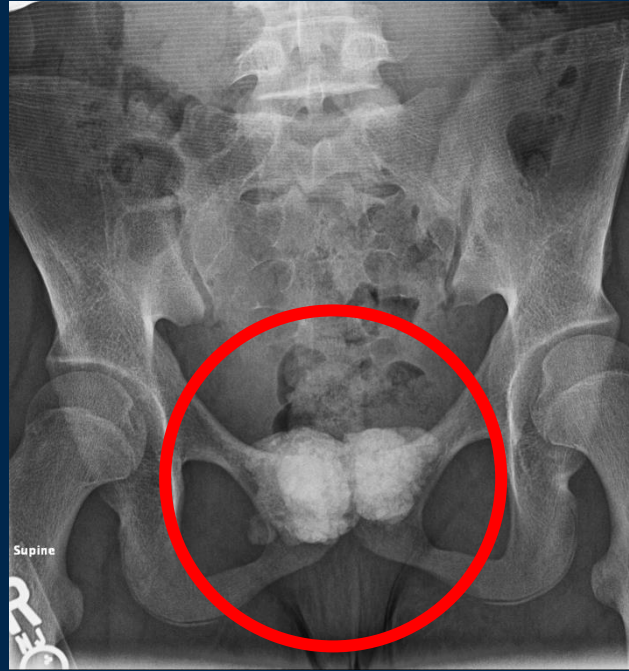

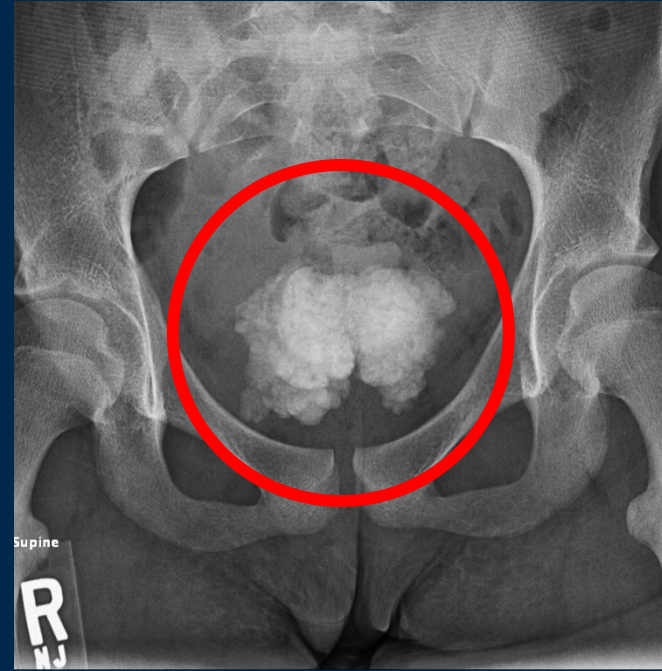

→ CT Abdomen/Pelvis

CT Abdomen/Pelvis with Contrast



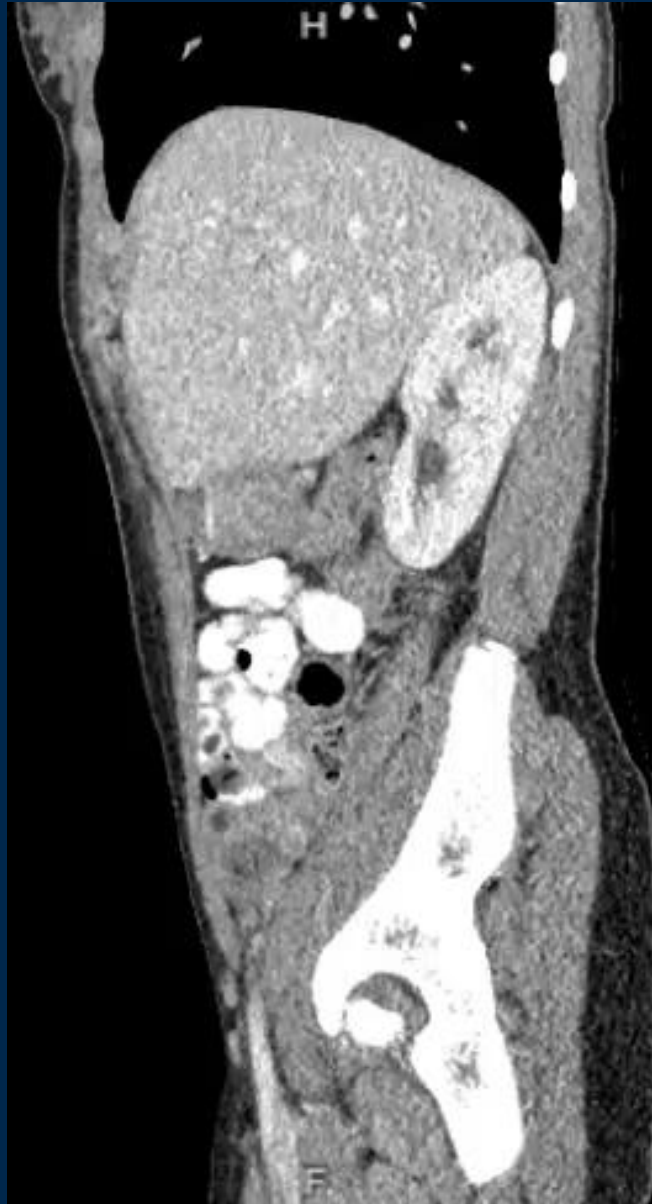

CT Abdomen/Pelvis with Contrast



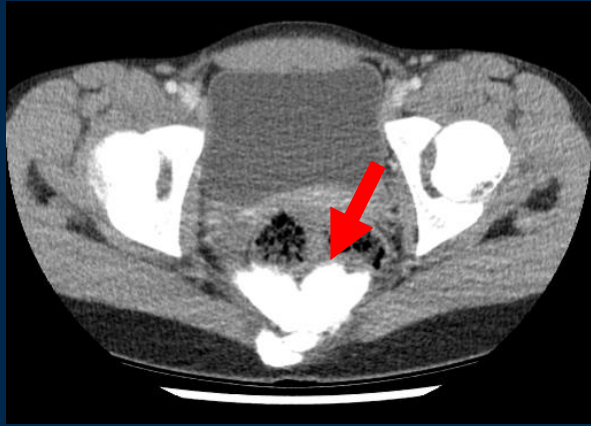

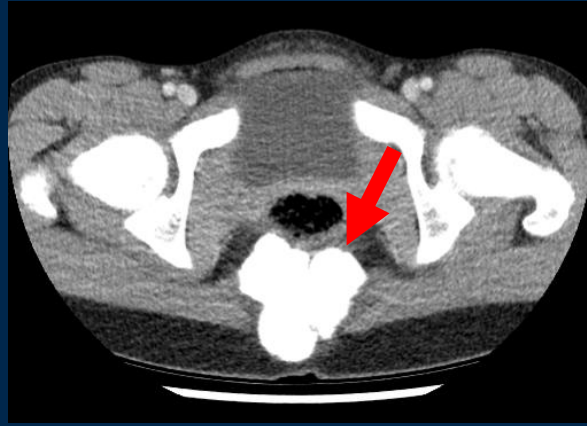

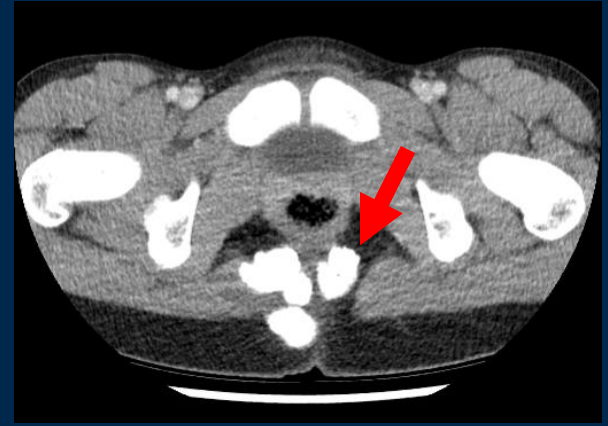

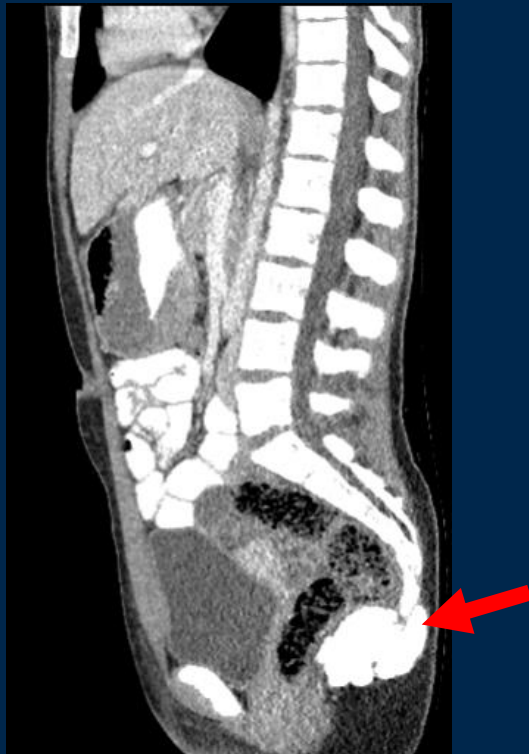

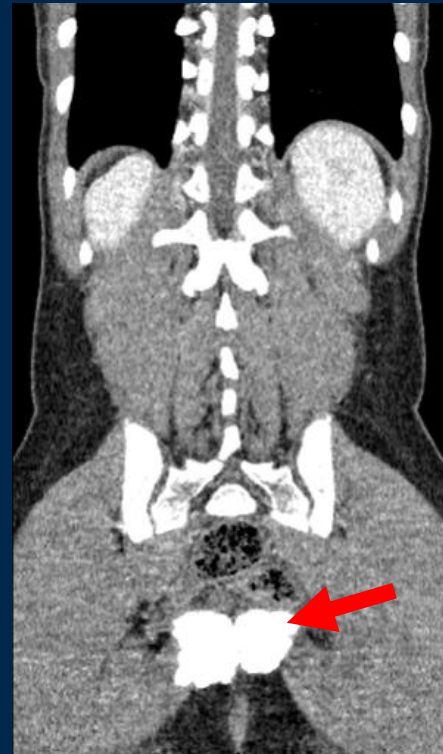

CT Findings

- Osseous, lobulated, calcified mass of the coccyx
- Mass size: 6.6 x 6.4 x 4.5 cm (L x AP x T)
- No evidence of fracture or trauma
- No definite fat or soft tissue component
- May reflect sequelae of sacrococcygeal teratoma, bone tumor with exuberant production of osseous matrix, or tumoral calcinosis

Multidisciplinary Work-Up & Diagnosis

- Pertinent labs



- Phosphate mildly elevated
- 1,25 (OH)₂ Vit D mildly elevated
- Calcium, PTH, rheum labs, other tumor markers and labs unremarkable

- IR Biopsy → tumoral calcinosis. no malignancy



- PET: increased uptake sacrum-coccyx, lungs
 - Lungs → infectious
 - No other apparent calcinosis
- Added history: pain onset 1.5 years prior

Tumoral Calcinosis (TC)

What is it?



- Rare, benign condition
- Calcium and phosphate deposition in soft tissues
- Often periarticular, or around joints or capsules

What causes it?

Genetics / Familial Inheritance

- Hyperphosphatemic
- Normophosphatemic

Secondary Causes

- Renal Failure
- 2° or 3°
Hyperparathyroidism
- Rheumatologic

Idiopathic

Triggered by
trauma?

Tumoral Calcinosis

Presentation:

Most frequently with African or Middle Eastern descent

Most often in 1st/2nd decade of life

Reduced ROM, +/- pain

One lesion or many, progressively enlarge

+/- corneal calcification, dental abnormalities

Locations:

Most common locations: hip, elbow, shoulder, foot, wrist

Case reports in TMJ, scalp, larynx, spine, sacrum, hand, knee

~7% cases involve spine → more likely to be painful

Coccyx is rare!



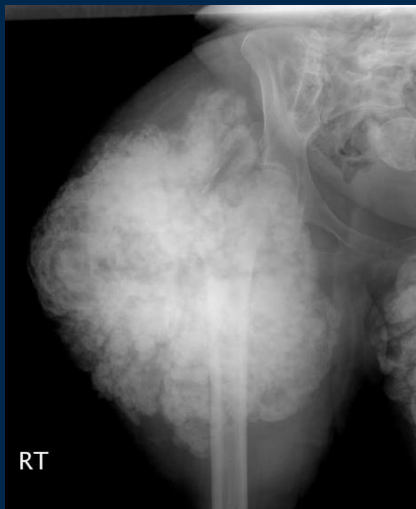

(2)

Classic Imaging Findings:

Lobulated, heterogenous, well-demarcated calcification

Most often along extensor surfaces and periarticular

No erosion or osseous destruction

Tumoral Calcinosis Diagnosis & Treatment

Role of imaging:



- Classic XR, CT, and MRI findings
- Help characterize concern for malignancy and need for surgery

Labs/Pathology:



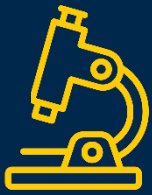

- Phosphate, Vit D, Ca^{2+} , PTH, GFR, rheum
- Characterize genetic concern
- Biopsy if uncertainty



Genetics Consultation:

- If concern for familial etiology

Treatment for Familial TC:



- Medical → low phos diet, phos binders
- +/- Surgical; recurrence possible

Back to the Case

- Genetics consult
 - Germline proximal chromosome 15 duplication (Prader-Willi and Angelman Syndromes region)
 - NOT thought to be cause of TC
 - Whole genome sequencing pending
- Medical management → lab abnormalities resolved
- Worsening pain, leg weakness, mass effect symptoms → surgical debulking



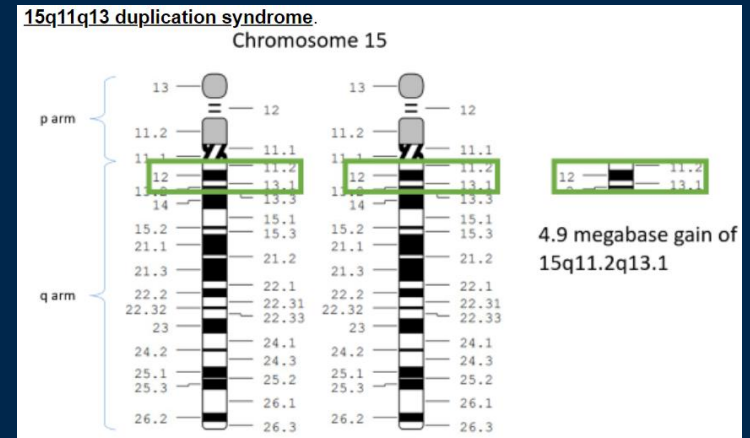

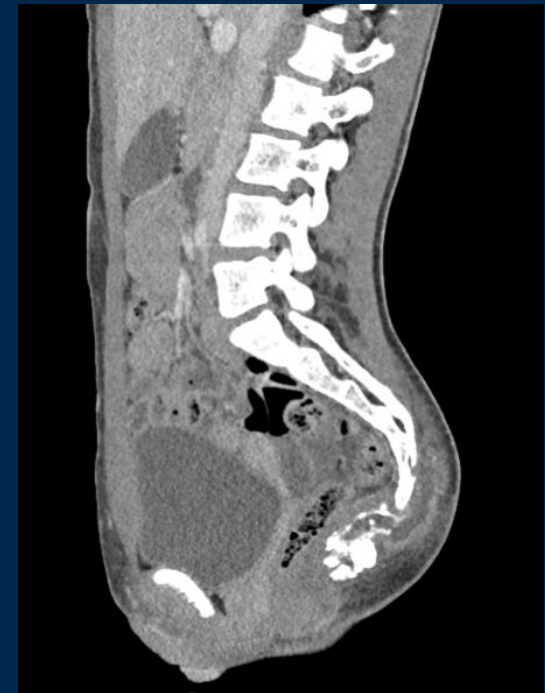

Post-op fluid collection and residual calcinosis

Tumoral Calcinosis Case Reports



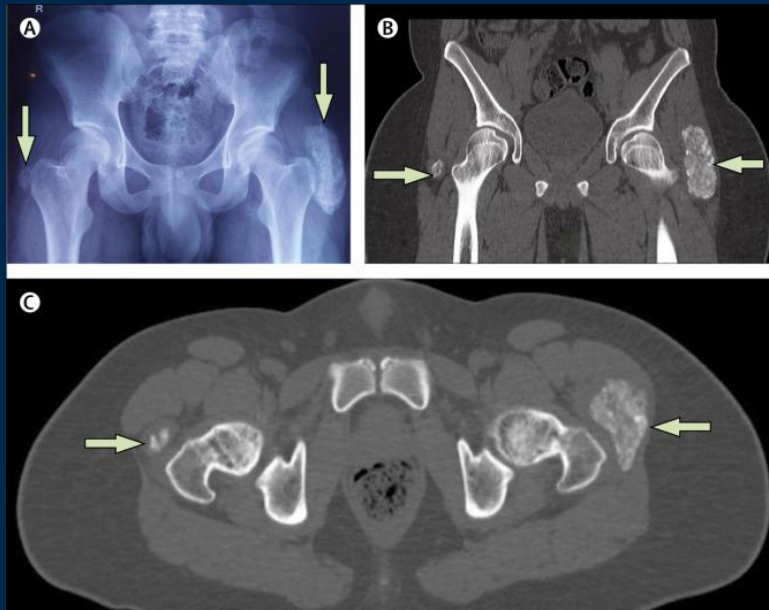

(10)



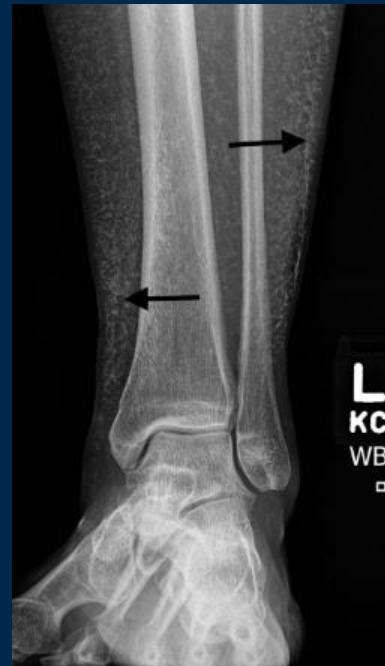

(11)



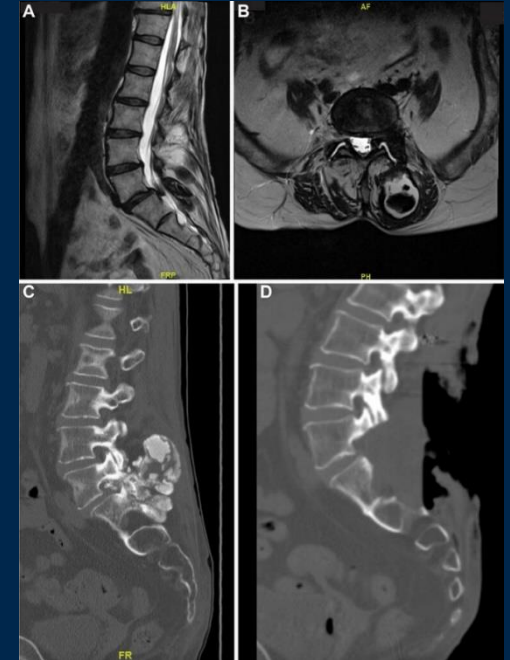

(12)



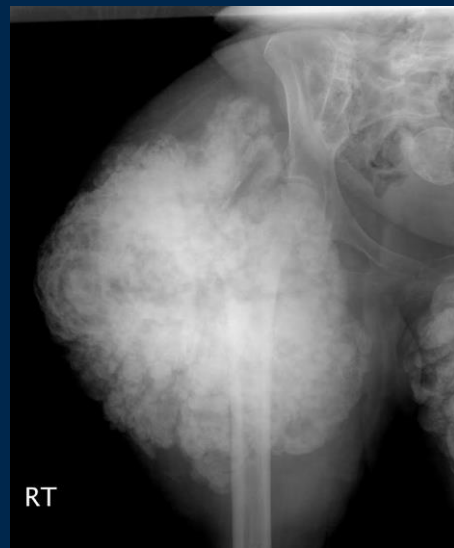

(2)



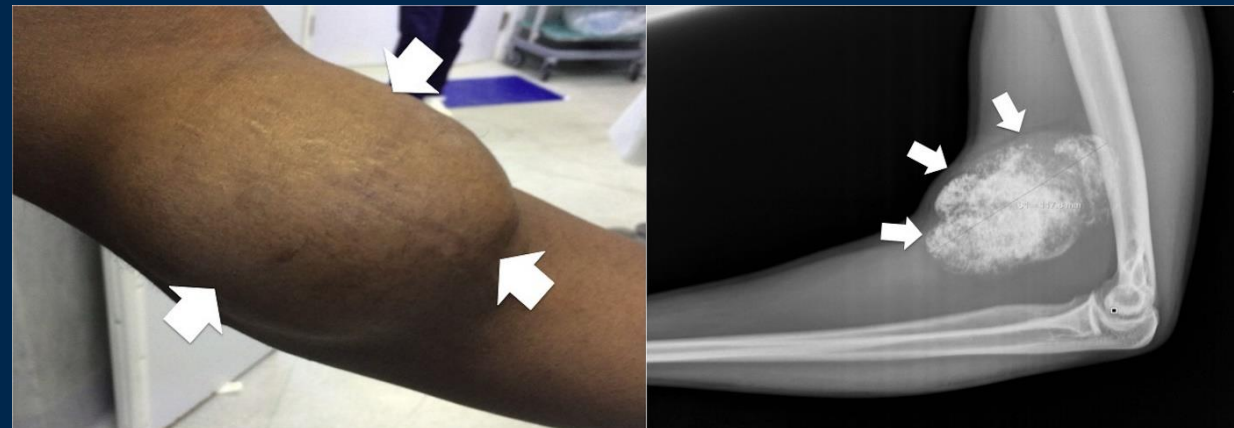

(13)

Take Home Points

1. Radiologists should consider tumoral calcinosis in masses with lobulated, heterogenous calcifications despite abnormal location.
2. The diagnosis of hyperphosphatemic familial tumoral calcinosis is multimodal and includes clinical presentation, radiographic findings, lab work, pathology, and genetic findings.
3. Tumoral calcinosis is a rare diagnosis with typical management based on case-reports and case series. Incidence and prevalence is unknown.

References

1. Ebot J, Nottmeier E. Tumoral calcinosis of the lumbar and cervical spine. *Journal of Clinical Neuroscience*. 2019;62:243-245. doi:<https://doi.org/10.1016/j.jocn.2018.12.015>
2. Sheikh Y, Morgan M. Tumoral calcinosis. *Radiopaedia*org. Published online January 23, 2015. doi:<https://doi.org/10.53347/rid-33786>
3. Caudron Y, S. Benichi, James S. Cervico-thoracic spine pseudo tumoral calcinosis - clinical case and review of the literature. *Neuro-chirurgie/Neurochirurgie*. 2022;68(4):461-463. doi:<https://doi.org/10.1016/j.neuchi.2021.12.007>
4. Anilkumar A, Högler W, Bursell J, et al. Successful treatment approaches for tumoral calcinosis in children and young people: A condition of diverse pathogenesis. *Bone*. 2024;182:117049. doi:10.1016/j.bone.2024.117049.
5. Martinez S, Vogler JB, Harrelson JM, Lyles KW. Imaging of tumoral calcinosis: new observations. *Radiology*. 1990;174(1):215-222. doi:<https://doi.org/10.1148/radiology.174.1.2294551>
6. Boyce AM, Lee AE, Roszko KL, Gafni RI. Hyperphosphatemic Tumoral Calcinosis: Pathogenesis, Clinical Presentation, and Challenges in Management. *Front Endocrinol (Lausanne)*. 2020;11:293. Published 2020 May 8. doi:10.3389/fendo.2020.00293.
7. Olsen KM, Chew FS. Tumoral Calcinosis: Pearls, Polemics, and Alternative Possibilities. *RadioGraphics*. 2006;26(3):871-885. doi:<https://doi.org/10.1148/rg.263055099>
8. Fathi I. Review of tumoral calcinosis: A rare clinico-pathological entity. *World Journal of Clinical Cases*. 2014;2(9):409. doi:<https://doi.org/10.12998/wjcc.v2.i9.409>
9. Tiwari V, Zahra F. Hyperphosphatemic Tumoral Calcinosis. *PubMed*. Published 2023. Accessed September 10, 2023. <https://www.ncbi.nlm.nih.gov/books/NBK572152/>
10. Tiwari V, Goyal A, Nagar M, Santoshi JA. Hyperphosphataemic tumoral calcinosis. *The Lancet*. 2019;393(10167):168. doi:[https://doi.org/10.1016/s0140-6736\(18\)33045-9](https://doi.org/10.1016/s0140-6736(18)33045-9)
11. Li WX, Stanek J. Hyperphosphatemic familial tumoral calcinosis in a dancer. *PM & R*. 2022;15(5):685-687. doi:<https://doi.org/10.1002/pmrj.12818>
12. Tang OY, Patricia Zadnik Sullivan, Tubre T, et al. Navigation-assisted resection of tumoral calcinosis of the lumbosacral spine: illustrative case. *Journal of neurosurgery Case lessons*. 2022;4(4). doi:<https://doi.org/10.3171/case22213>
13. Marco Di Serafino, Gioioso M, Severino R, et al. The idiopathic localized tumoral calcinosis: the “chicken wire” radiographic pattern. *Radiology case reports*. 2017;12(3):560-563. doi:<https://doi.org/10.1016/j.radcr.2017.03.023>

Thank you!